

The Brazilian Journal of INFECTIOUS DISEASES



www.elsevier.com/locate/bjid

Letter to the Editor

Tuberculosis associated with transient hemolytic anemia responsive to tuberculosis chemotherapy: a case report

Dear Editor,

Tuberculosis has a broad array of manifestations. Hemolytic anemia is a rare cause of tuberculosis associated anemia. It is important to recognize given its severe implications. An 18-year-old teenager with a confirmed diagnosis of tuberculosis associated with a positive direct coombs test and anemia, responsive to anti-tuberculosis chemotherapy without the use of corticosteroids is presented. She presented a history of chronic asthenia, weight loss, intermittent fever, night sweats, cough and diarrhea without a history of medication use or transfusions, and was admitted at the Hospital Adriano Jorge, Manaus, Brazil. She appeared emaciated, pale, febrile, tachycardic, and dyspneic. She demonstrated fine rales in the left apex. The laboratory findings showed: hemoglobin 8.3 g/dL, hematocrit 27%, MVC 82.1, MCH 25.2, WBC 5.650 (77.4% neutrophils, 11.3% lymphocytes, 10.4% monocytes, 0.9% eosinophiles), platelet count 547,000, positive direct coombs test (IgG), and albumin 2.42 g/dL. In three days, the patient demonstrated a drop in her hemoglobin to 6.6 g/dL, which responded appropriately to transfusion. Chest X-ray revealed a cavitation in the left pulmonary apex. Chest CT confirmed and also demonstrated a tree-inbud pattern. Her sputum was positive for acid-fast bacilli (AFB). A PPD test was 20 mm. Abdominal CT scan revealed cecum thickening and colonoscopy showed cecal stenosis with diffuse polypoid lesions (Fig. 1). Colonoscopy biopsied culture was positive for Mycobacterium tuberculosis. Standard blood, urine and stool cultures; AFB exam of urine and stool; thick blood smear; anti-nuclear factor and HIV test were all negative. Tuberculosis chemotherapy of rifampicin, isoniazid, pyrazinamide and ethambutol (RIPE) was initiated. The hemoglobin normalized without further transfusions, and the coombs test became negative. Corticosteroids therapy was not necessary. Anemia in tuberculosis is caused by nutritional deficiency, malabsorption and bone marrow suppression.^{1,2} Hemolytic anemia is rare but important to recognize because the use of immunosuppressants may worsen the infectious process and anti-tuberculosis therapy is the definitive treatment. We describe first a Brazilian patient with tuberculosis

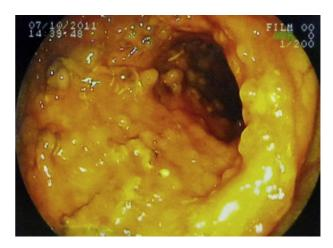

Fig. 1 – Colonoscopy showing cecal stenosis with diffuse polypoid lesions.

and transient hemolytic anemia responsive to tuberculosis chemotherapy without the use of corticosteroids. Both transfusions and anti-tuberculosis drugs are known to cause hemolytic anemia, but, in this case, the hemolysis preceded all interventions. Adults with transient hemolytic anemia secondary to tuberculosis demonstrate a self-limited hemolysis that is responsive to RIPE without corticosteroids.^{3–7} Children, however, tend to demonstrate a more severe symptomatology that may benefit from corticosteroids. In India, a case was reported of disseminated tuberculosis and hemolytic anemia (Hb 1.8 g/dL) in an 8-year-old girl. This patient required transfusions and corticosteroids, but showed clinical improvement only after the start of anti-tuberculosis drugs.8 Gupta et al. reported intestinal tuberculosis and hemolytic anemia (Hb 6 g/dL) in an 8-year-old Indian boy who also received corticosteroids but improved only after initiating anti-tuberculosis therapy. 9 Normalization of the hematologic parameters only with anti-tuberculosis therapy is proof that tuberculosis should be listed among the infectious causes of hemolytic anemia. Hemolytic anemia can be a fatal complication and, in

severe cases, the use of corticosteroids may be indicated but should be used judiciously. Tuberculosis being a common disease, the association with transient hemolytic anemia should be recognized and treated appropriately.

Conflict of interest

The authors have no conflicts of interest to declare.

Acknowledgement

We thank the patient for authorizing us to use her clinical examination.

REFERENCES

- Glasser RM, Walker RI, Herion JC. The significance of hematologic abnormalities in patients with tuberculosis. Arch Intern Med. 1970;125:691–5.
- Cameron SJ. Tuberculosis and the blood: a special relationship? Tubercle. 1974;55:55–72.
- Kuo PH, Yang PC, Kuo SS, Luh KT. Severe immune hemolytic anemia in disseminated tuberculosis with response to antituberculosis therapy. Chest. 2001;119:1961–3.
- Chen HC, Huang IT, Wang HC. Severe hemolytic anemia due to active pulmonary tuberculosis. Fooyin J Health Sci. 2010;2:113–211.
- Abba AA, Laajam MA, Al Majid FM. Autoimmune hemolytic anemia associated with intestinal tuberculosis. Ann Saudi Med. 2002;22:68–9.
- Turgut M, Uzun O, Kelkitli E, Özer O. Pulmonary tuberculosis associated with autoimmune hemolytic anemia: an unusual presentation. Turk J Hematol. 2002;19:477–80.
- Nandennavar M, Cyriac S, Krishnakumar, Sagar TG. Immune hemolytic anemia in a patient with tuberculous lymphadenitis. J Global Infect Dis. 2011;3:89–91.

- 8. Bakhshi S, Rao IS, Jain V, Arya LS. Autoimmune hemolytic anemia complicating disseminated childhood tuberculosis. Indian J Pediatr. 2004;71:549–51.
- 9. Gupta V, Bhatia BD. Abdominal tuberculosis with autoimmune hemolytic anemia. Indian J Pediatr. 2005;72:175–6.

Izabella Picinin Safe* Fundação de Medicina Tropical – Dr. Heitor Vieira Dourado (FMT-HVD), Manaus, AM, Brazil

Connor O'brien Columbia University College of Physicians and Surgeons, New York, United States

Fernando Rogério Lara Ferreira, Márcia Lidiane Vasconcelos Dias de Souza Fundação Hospital Adriano Jorge (FHAJ), Manaus, AM, Brazil

Rajendranath Ramasawmy Fundação de Medicina Tropical – Dr. Heitor Vieira Dourado (FMT-HVD), Universidade Nilton Lins, Manaus, AM, Brazil

* Corresponding author at: Fundação de Medicina Tropical – Dr. Heitor Vieira Dourado (FMT-HVD), Avenida Pedro Teixeira 25, Dom Pedro, Manaus, 69040-000, AM, Brazil. Tel.: +55 92 21273442.

E-mail addresses: izabellasafe@yahoo.com.br (I.P. Safe), ramasawm@gmail.com (R. Ramasawmy).

Received 28 March 2012

Available online 3 January 2013

1413-8670 © 2013 Elsevier Editora Ltda.

Accepted 14 April 2012

Este é um artigo Open Access sob a licença de CC BY-NC-ND http://dx.doi.org/10.1016/j.bjid.2012.04.004